Electronic Supplementary Material (ESI) for Food & Function. This journal is © The Royal Society of Chemistry 2019



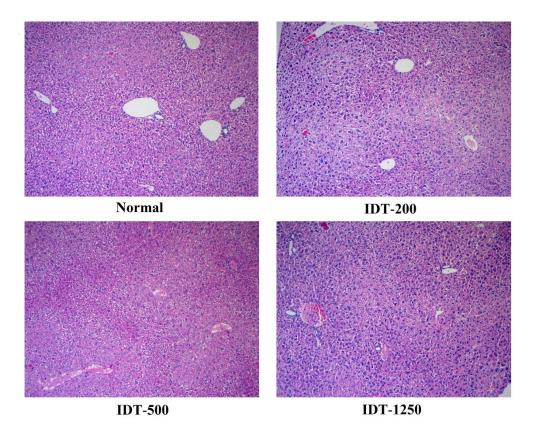

Supplementary Figure 1. Hematoxylin-Eosin (HE) staining of liver tissue in 4 group mice. The magnification was $\times 100$. Normal group: sterilized water 0.2mL/20g BW (body weight); IDT-200: Instant dark tea (IDT) 200 mg/kg BW; IDT-500: IDT 500 mg/kg BW; IDT-200: IDT 1250 mg/kg BW.