Tumor Incidence (%)

The percentage of tumor incidence in both ventral and dorsolateral prostate is summarized in Fig. 1. MNU + T-treated rats showed hyperplasia, dysplasia and prostatic intraepithelial neoplasia. No tumor incidence was observed in rats treated with quercetin alone and control rats.

Fig. 1



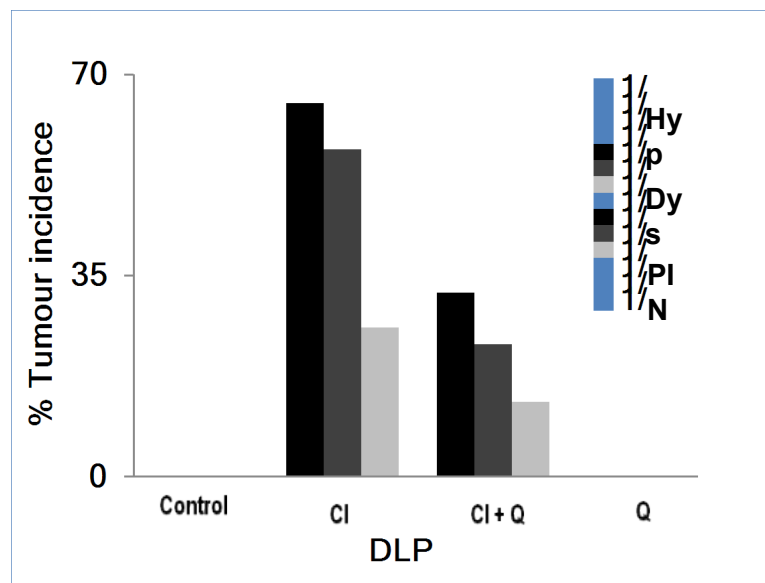

A) DLP



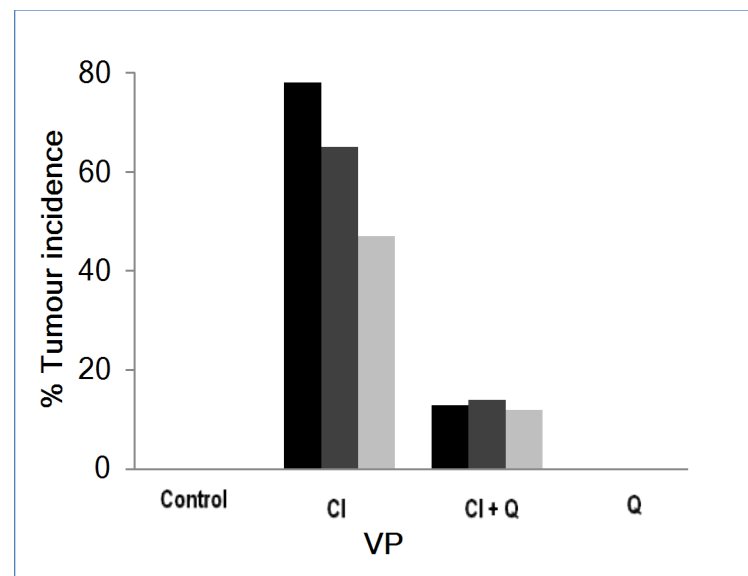

B) VP